# Journal of CONTACT LENS RESEARCH & SCIENCE

Proceedings of the International Forum on Scleral Lens Research

# VAULTING CORNEO-LIMBUS – A SCLERAL LENS BRIDGE TOO FAR?

Jan PG Bergmanson OD, PhD, PhD hc, DSc, FCOptom, FAAO, FSLS

Texas Eye Research and Technology Center, University of Houston College of Optometry, Houston, Texas

The original scleral lenses (SGP), fitted over a hundred years ago, were designed to vault over the cornea and limbus and to land on the conjunctiva over the sclera. Among current SGP practitioners there appears to be a general agreement on the validity of this approach, so the philosophy of the desired SGP fit has not changed in this respect (Figure 1). Yet the SGPs available to practitioners come in sizes typically ranging between 13 and 20 mm in overall diameter. This reality may be interpreted to mean that there is a huge individual variation in the corneo-limbal diameter or that there is a disagreement on what this dimension truly amounts to. The purpose of this article is to establish what it is that we know and what still needs to be determined.

#### **METHODS**

Current literature was reviewed and a cadaver eye from a US eye bank was obtained to initiate research

on the morphology and the associations of the regional tissues, which are derived from the outer coat and the uvea. Scanning and transmission electron microscopy observations utilized a Gatan 3View instrument. Tissues were prepared using a protocol established in our laboratory.<sup>1</sup>

### RESULTS

Current anatomical literature indicated that for corneal dimensions we depend on one source and that the limbus width has only been estimated and not measured (Table 1). Microscopic anatomical assessment suggested that internally the limbus is limited to trabecular meshes and that the apex of the filtration angle recess is peripheral to the limbus (Figure 2). The anterior limitations of the limbus were difficult to establish microscopically because of inherent postmortem epithelial changes.

**FIG. 1** OCT image illustrating a scleral gas-permeable lens vaulting without touching the central and peripheral cornea in this field of view. This cornea has a history of radial keratotomy. Published with permission from Dr. Thomas Arnold, Sugarland, Texas.

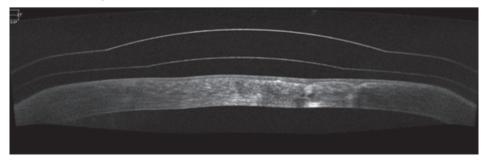

J Cont Lens Res Sci Vol 2(Special Issue 1):e4-e7; June 13, 2018 This article is distributed under the terms of the Creative Commons Attribution-Non Commercial 4.0 International License. Author Copyright.

**FIG. 2** Angle recess. This view shows the tissues contributing to the filtration angle. Red arrows - 1 indicates the most anterior trabecular meshes and represents the most central region of the posterior limbus; 2 indicates the most peripheral extreme of the trabecular meshes and demarcates the peripheral border of limbus; 3 indicates the angle recess apex and is peripheral to the limbus and is formed by uveal tissue (U). White asterisk indicates the canal of Schlemm; I - iris; C - cornea; T - Trabeculum; S - sclera. Wide field transmission electronmicrograph of a human specimen. Published with permission from Jan Bergmanson; *Clinical Ocular Anatomy and Physiology*, 25th Edition, 2018

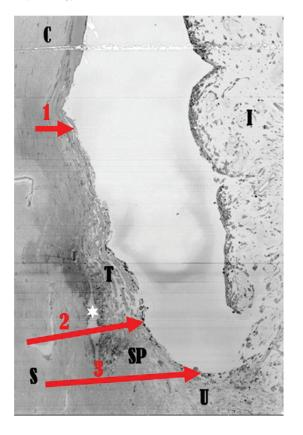

#### DISCUSSION AND CONCLUSIONS

The present study highlighted the antiquity and insufficiency of the information currently available. For corneal dimension we depend on studies conducted a century ago and limbus has yet to be measured. Therefore, the corneo-limbal dimension, over which we need the SGP to vault without contacting the ocular surface, has yet to be accurately determined. Before this determination may be made, it is concluded, the anatomical components of the region must first be defined to establish reference points for such measurements. Ultimately, these morphological reference points may be utilized for clinical *in vivo* measurements.

#### ACKNOWLEDGEMENTS

The author would like to gratefully acknowledge the intellectual and technical contributions by Mr. Lorenzo Anderson, Dr. Thomas Arnold and Dr. Maria Walker.

J Cont Lens Res Sci Vol 2(Special Issue 1):e4-e7; June 13, 2018 This article is distributed under the terms of the Creative Commons Attribution-Non Commercial 4.0 International License.

Reference	Corneal Diameter	Limbal Width
System of Ophthalmology: The Anatomy of the Visual System (Duke-Elder and Wybar, 1961)	11.7 × 10.6 mm	1 mm
Histology of the Human Eye (Hogan and Alvarado, 1971)	11.7 × 10.6 mm	1 mm
Physiology of the Eye: An Introduction to the Vegetative Functions (Fatt and Weissman, 1992)	11.7 × 10.6 mm	not stated
Wolff's Anatomy of the Eye and Orbit (Bron, Tripathi and Tripathi, 1997)	11.7 × 10.6 mm	1.5 × 2 mm
Clinical Anatomy of the Eye (Snell and Lemp, 1998)	11.7 × 10.6 mm	1.5–2.0 mm
The Human Eye: Structure and Function (Oyster, 1999)	11.7 × 10.6 mm	1.5 mm
Biomedical Foundations of Ophthalmology (Smolek and Klyce, 2000)	11.7 × 10.6 mm	not stated
Clinical Anatomy and Physiology of the Visual System (Remington, 2012)	12 × 11 mm	1.5–2 mm
Gray's Anatomy: The Anatomical Basis of Clinical Practice (Douglass and Lawrenson, 2016)	11.7 × 10.6 mm	not stated
Clinical Ocular Anatomy and Physiology (Bergmanson, 2018)	11.7 x 10.6 mm	1 mm
Anatomy of the Eye and Orbit (Freddo and Chaum, 2017)	11.7 × 10.6 mm	1–2 mm

**TABLE 1** Corneo-Limbal Dimensions According to Current Literature

After and updated from Bergmanson, Marinez, Clin Exp Optom, 2017,100, 522-528.

## BIBLIOGRAPHY

- Bergmanson JPG. Cornea & limbus and filtration angle. In: Bergmanson JPG (ed.) Clinical Ocular Anatomy and Physiology. 25th ed. Houston: Texas Eye Research and Technology Center; 2018.
- 2. Bron A, Tripathi R and Tripathi B. The cornea and sclera. In: Wolff's Anatomy of the Eye and the Orbit. 8th edn. London: Chapman & Hall Medical; 1997..
- Douglas R and Lawrenson J. Eye. In Gray's Anatomy: The Anatomical Basis of Clinical Practice. 41st ed. Philadelphia: Elsevier Limited; 2016.
- 4. Duke-Elder S and Wybar KC. The Cornea. In: System of Ophthalmology. Volume 2: The Anatomy of the Visual System. St Louis: Mosby; 1961.
- Fatt I and Weissman B. Cornea I: Form, swelling pressure, transport processes, and optics. In: Fatt I and Weissman B (eds) Physiology of the Eye: An Introduction to the Vegetative Functions. 2nd edn. Stoneham: Butterworth-Heinemann; 1992.
- 6. Freddo T and Chaum, E. Cornea and The Conjunctiva and the Limbus. In: Anatomy of the Eye and Orbit. Philadelphia: Walter Kluwer; 2017.

J Cont Lens Res Sci Vol 2(Special Issue 1):e4-e7; June 13, 2018 This article is distributed under the terms of the Creative Commons Attribution-Non Commercial 4.0 International License.

- Hogan MJ and Alvarado JA, Weddell JE. The Cornea. In: Histology of the Human Eye. Philadelphia: WB Saunders; 1971.
- Mathew JH, Goosey JD, Söderberg PG, and Bergmanson JPG. Lamellar changes in the keratoconic cornea. Acta Ophthalmologica 2015;93(8):767–73. doi: 10.1111/ aos.12811.
- 9. Oyster C. The Cornea and the Sclera & The Limbus and the Anterior Chamber. In: Oyster, C. (ed.) The Human Eye: Structure and Function. Sunderland: Sinauer Associates; 1999.
- Remington L. Cornea and Sclera. In Remington L. (ed.) Clinical Anatomy and Physiology of the Visual System. 3rd edn. St. Louis: Elsevioer Butterworth-Heinemann; 2012.
- 11. Smolek M and Klyce S. Cornea. In: Duane T and Ea J. (eds) Biomedical Foundations of Ophthalmology. Vol 1. 1st edn. Philadelphia: Lippincott Williams & Wilkins; 2000.
- 12. Snell R and Lemp M. The Eyeball. In: Snell R. and Lemp M. (eds) Clinical Anatomy of the Eye. 2nd edn. Malden: Blackwell Science; 1998.